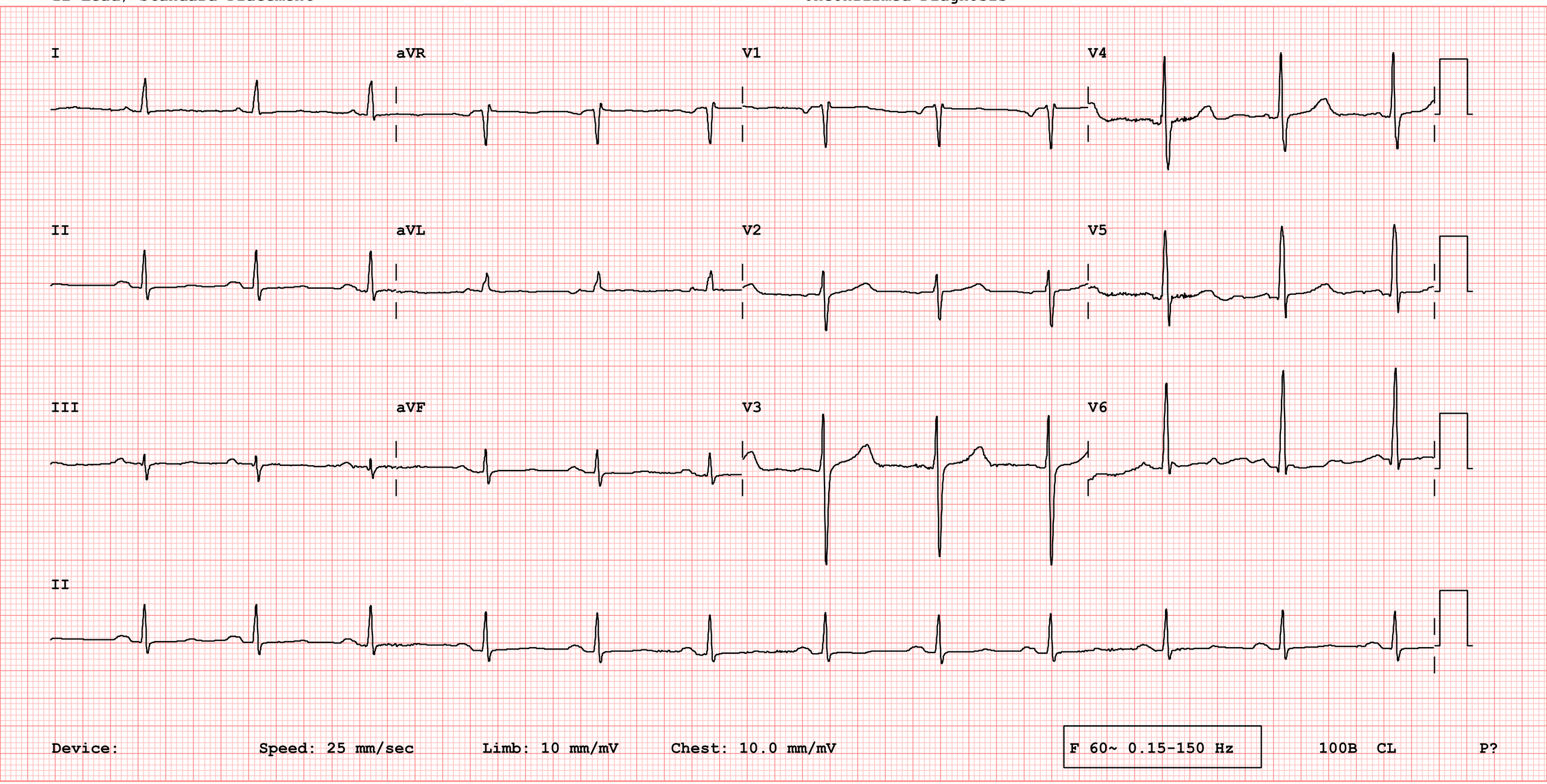
PAKA KUMARASWAMY 15/10/2020 11:13:12

67 Years Male SRINIVASA HEART CENTRE,HNK,WGL.

Rate	73	. SINUS RHYTHM	normal P axis, V-rate 50- 99
RR	822	. PROBABLE LEFT ATRIAL ENLARGEMENT	P >50mS, <-0.10mV V1
PR	189	. RSR' IN V1 OR V2, PROBABLY NORMAL VARIANT	small R' only
QRSD	88	. BORDERLINE T WAVE ABNORMALITIES	T/QRS ratio < 1/20 or flat T
QT	431	. BASELINE WANDER IN LEAD(S) V6	
QTcB	475		
QTcF	460		
--AXIS--			
P	60		
QRS	17		
T			

- BORDERLINE ECG -

12 Lead; Standard Placement Unconfirmed Diagnosis



Device: Speed: 25 mm/sec Limb: 10 mm/mV Chest: 10.0 mm/mV F 60~ 0.15-150 Hz 100B CL P?